

A Large Goiter in a Euthyroid Child Due to a Thyroglobulin Gene Defect

Arnold H. Slyper MD

Lehigh Valley Health Network, Arnold_H.Slyper@lvhn.org

Pia Hermanns MS, PhD

Jessica Okamoto RN

Lehigh Valley Health Network, Jessica.Okamoto@lvhn.org

Leeyat Slyper

Lehigh Valley Health Network

Follow this and additional works at: <https://scholarlyworks.lvhn.org/pediatrics>



Part of the [Endocrine System Commons](#), [Pediatric Nursing Commons](#), and the [Pediatrics Commons](#)

Published In/Presented At

Slyper, A., Hermanns, P., Okamoto, J., & Slyper, L. (2011, May). *A large goiter in a euthyroid child due to a thyroglobulin gene defect.*

Poster presented at: The Society for Pediatric Research Annual Meeting, Denver, CO.

This Poster is brought to you for free and open access by LVHN Scholarly Works. It has been accepted for inclusion in LVHN Scholarly Works by an authorized administrator. For more information, please contact LibraryServices@lvhn.org.

A Large Goiter in a Euthyroid Child Due to a Thyroglobulin Gene Defect

Arnold H Slyper, MD¹, Pia Hermanns, MSc, PhD², Jessica Okamoto, RN¹, Joachim Pohlenz, MD², Leeyat Slyper¹, and Samuel Refetoff, MD³

¹Pediatric Endocrinology, Lehigh Valley Hospital, Allentown, PA, United States; ²Pediatric Endocrinology, Johannes Gutenberg Children's Hospital, Mainz, Germany and ³Medicine, Pediatrics and Genetics, University of Chicago, Chicago, Illinois, United States.

Abstract

Background: A large goiter in a euthyroid child is an unusual presentation for thyroid dysmorphogenesis.

Objective: To describe a euthyroid child with a large goiter due to a thyroglobulin gene defect.

Design/Methods: Genetic testing for a thyroglobulin gene defect.

Results: This 10 year old Pakistani female presented with a large goiter. She had been on levothyroxine (L-T4) since age 6, but hormonal replacement had been discontinued 2 years previously for financial reasons. As a consequence, her thyroid gland had enlarged. The parents are first cousins. Her thyroid gland was extremely enlarged, having a volume of approximately 96 cc. Initial laboratory tests showed: T4 1.6 ug/dL (5-12), free T4 0.47 ng/dL (0.71-1.63), free T4 by equilibrium dialysis 0.6 ng/dL (0.8-2.6), T3 2.37 ng/mL (0.6-1.81), free T3 5.05 pg/mL (2.3-4.2), TSH 2.84 ulu/mL, thyroglobulin 1 ug/L (2-30), thyroxine binding globulin 14 mcg/mL, thyroglobulin and thyroid peroxidase antibodies negative, plasma iodine 30 ug/L (40-92), and 24-hour urine for iodine 115 mcg (100-460). A thyroid ultrasound showed a markedly enlarged hypervascular gland, with a solid, less vascular nodule measuring 1.3 x 1.6 x 1.3 cm nodule in the lower pole of the left lobe. Because of the low free T4 with normal TSH she was evaluated for hypopituitarism with levels of IgF-1, IgF-BP3 and an ACTH stimulation test, and this testing was normal. She was placed on levothyroxine (L-T4) 75 mcg once daily, and a 3-month course of iodine because of her low plasma iodine. Over the next 1 years her thyroid gland decreased only slightly in size. While off L-T4 for 4 weeks, 4-hour radioiodide uptake was 93.8% and 24 hour uptake 91.3% (10-30). The nodule previously detected in the left lower lobe was shown to be cold on scanning. Genetic testing revealed a splice donor site mutation in intron 30 (IV30 SD 1G>C) of the thyroglobulin gene. The patient was a homozygote for this mutation, and her parents, two sisters and 1 brother were heterozygous carriers. A fine needle aspiration of her thyroid nodule was carried out because of the risk of malignancy in this condition and this showed changes suggestive of nodular hyperplasia.

Conclusions: Thyroid dysmorphogenesis needs to be considered in a euthyroid child with a goiter.

Introduction:

Patients with thyroid dysmorphogenesis usually present with congenital hypothyroidism in the neonatal period. However, thyroid dysmorphogenesis can also present later in childhood with a large goiter. A euthyroid patient is described who presented with a large goiter and was shown to have a thyroglobulin gene defect.

Case Presentation:

This 10 year old Pakistani female presented with a large goiter. She had been on levothyroxine (L-T4) since age 6, but hormonal replacement had been discontinued 2 years previously for financial reasons. As a consequence, her thyroid gland had enlarged. The parents are first cousins.

On physical examination her thyroid gland was extremely enlarged, having a volume of approximately 96 cc. The physical examination was otherwise unremarkable.

Initial laboratory testing: T4 1.6 ug/dL (5-12), free T4 0.47 ng/dL (0.71-1.63), free T4 by equilibrium dialysis 0.6 ng/dL (0.8-2.6), T3 2.37 ng/mL (0.6-1.81), free T3 5.05 pg/mL (2.3-4.2), TSH 2.84 ulu/mL, thyroglobulin 1 ug/L (2-30), thyroxine binding globulin 14 mcg/mL, thyroglobulin and thyroid peroxidase antibodies negative, plasma iodine 30 ug/L (40-92), and 24-hour urine for iodine 115 mcg (100-460).

Because of her low free T4 with normal TSH she was evaluated for hypopituitarism with levels of IgF-1, IgF-BP3 and an ACTH stimulation test, and this testing was normal. She was placed on levothyroxine (L-T4) 75 mcg once daily, and a 3-month course of iodine because of her low plasma iodine. Over the next 1 years her thyroid gland decreased only slightly in size, although with TSH suppression to slightly below the normal range a further decrease in size was achieved.

Her thyroid ultrasound showed a markedly enlarged hypervascular gland, with a solid, less vascular nodule in the lower pole of the left lobe measuring 1.3 x 1.6 x 1.3 cm.

A radioiodine scan was also performed. While off L-T4 for 4 weeks, her 4-hour radioiodide uptake was 93.8% and 24 hour uptake 91.3% (10-30). The nodule previously detected in the left lower lobe was cold (figure 1).

Because of the risk of malignancy in this condition, a fine needle aspiration of her thyroid nodule was carried out and this showed changes of nodular hyperplasia.

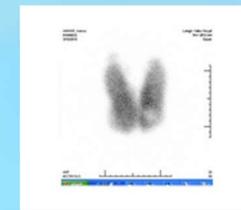

Figure 1. Radioactive iodine thyroid scan showing a very large goiter with a cold nodule in the left lower lobe.

Genetic Testing:

Genetic testing revealed a splice donor site mutation in intron 30 (IV30 SD 1G>C) of the thyroglobulin gene. The patient was a homozygote for this mutation, and her parents, two sisters and one brother were heterozygous carriers.

Discussion:

The clinical spectrum of patients with a thyroglobulin gene defect ranges from severe hypothyroidism to euthyroidism. The majority of patients present with a goiter at or shortly after birth. A number of euthyroid patients with this defect have been described.¹⁻⁴ The partial splicing defect in this patient would have prevented the development of hypothyroidism.

A number of features in this patient are suggestive of a thyroglobulin gene defect. Blood levels of thyroglobulin are usually low to low-normal, whereas elevated levels are frequently found in other forms of thyroid dysmorphogenesis. Also typical is a low level of free T4 with an elevated free T3 level resulting in an elevated free T3/free T4 ratio. This abnormal ratio is probably due to increased type 2 iodothyronine deiodinase activity. Radionucleotide uptake is typically increased, and in this patient was extremely high.

Conclusions:

Thyroid dysmorphogenesis should be considered in a euthyroid child with a large goiter and no evidence of autoimmune thyroiditis. Basic laboratory testing can be helpful in diagnosis.

References:

- 1 Rivolta CM, Targoni HM. Molecular advances in thyroglobulin disorders. Clin Chim Acta 2006;374:8-24.
- 2 Corral J, Martin C, Perez R et al. Thyroglobulin gene point mutation associated with non-endemic simple goiter. Lancet 1993; 341:462-464.
- 3 Perez-Centeno C, Gonzalez-Sarmiento R, Mories MT et al. Thyroglobulin exon 10 gene point mutation in a patient with endemic goiter. Thyroid 1996;6:423-427.
- 4 Gonzalez-Sarmiento R, Corral J, Mories MT, Corrales JJ et al. Monoallelic deletion in the 5' region of the thyroglobulin gene as a cause of sporadic nonendemic simple goiter. Thyroid 2001;11:789-793.